

10/541595

1 / 8



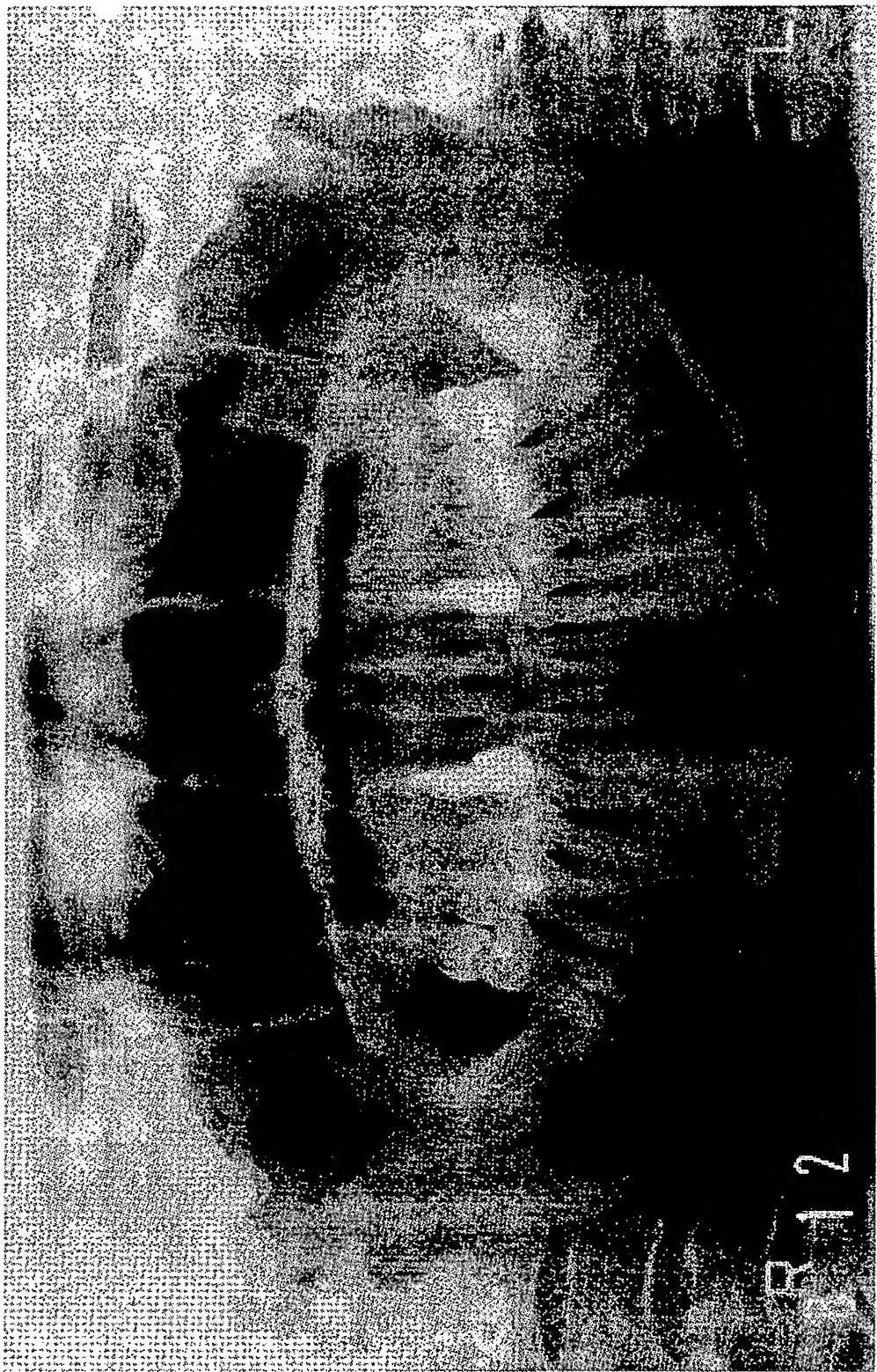

FIG. 1

R 1 2

(a) MANDIBLE IN PANORAMIC RADIOGRAPH



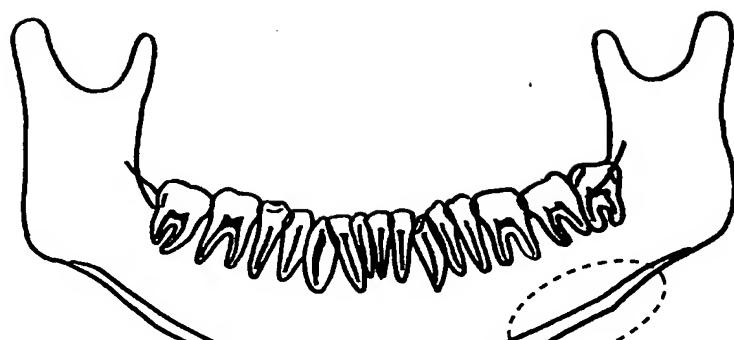

(b) NORMAL CORTICAL BONE



(c) CORTICAL BONE OF PERSON WITH DECREASED BONE DENSITY

FIG. 2

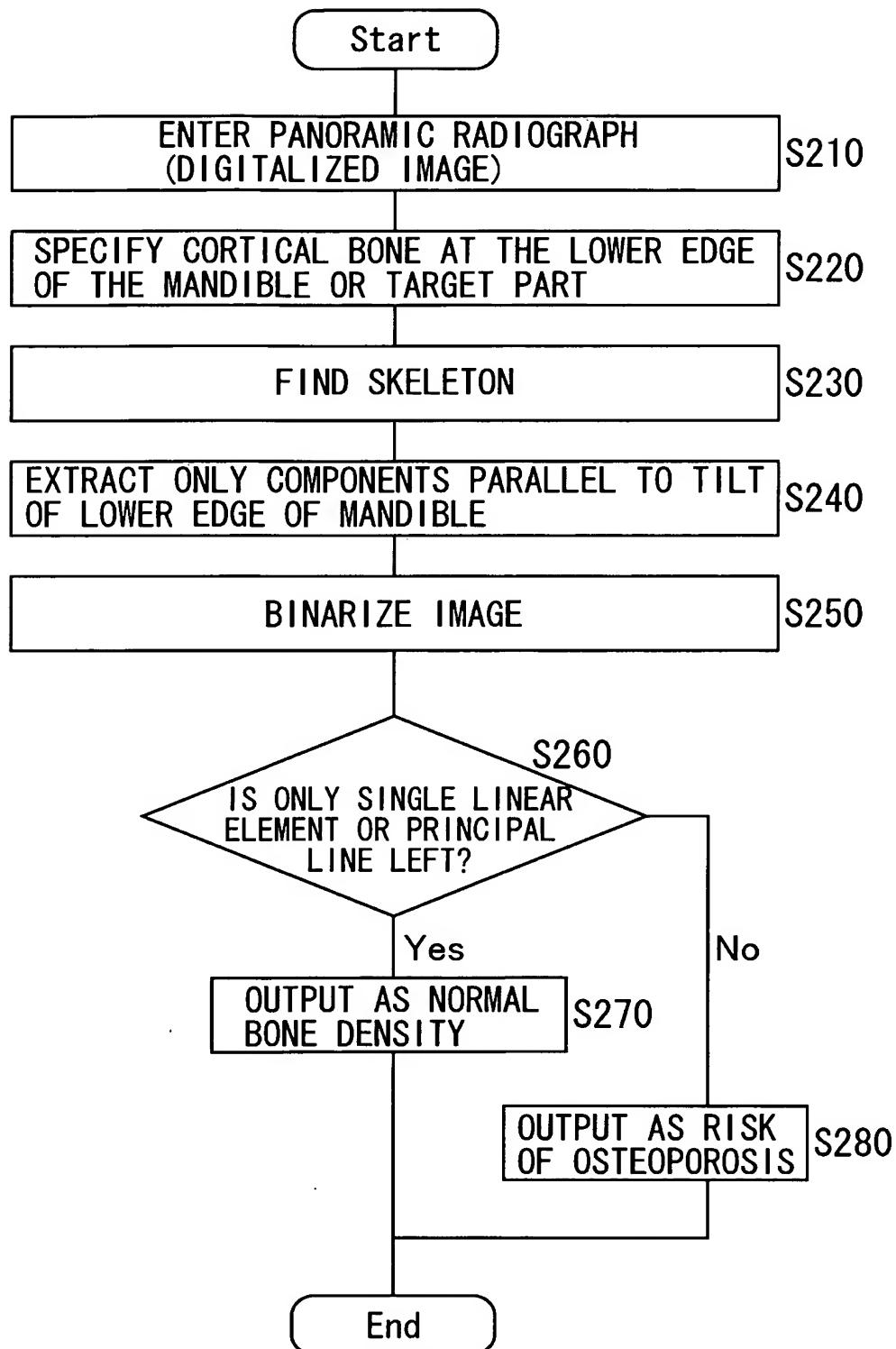

FIG. 3

(a)



(b)



(c)

FIG. 4

(a)



(b)



(c)



FIG. 5

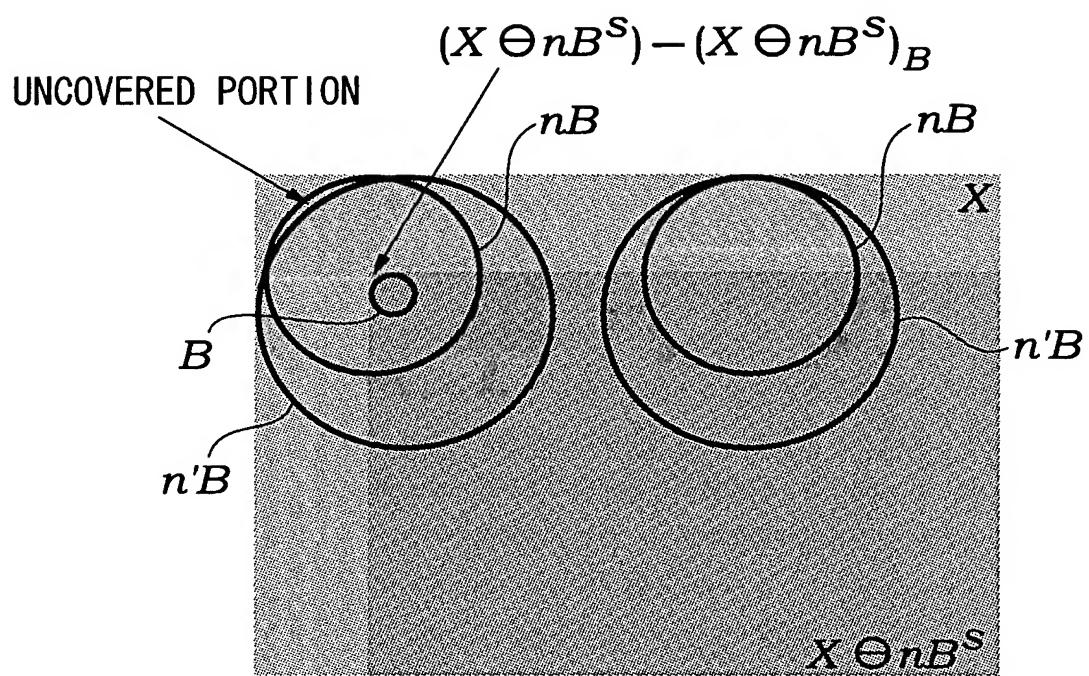

FIG. 6

(a) FIGURE X



(b) DEPLOY SIMILAR FIGURES nB TO A STRUCTURAL ELEMENT THROUGHOUT FIGURE



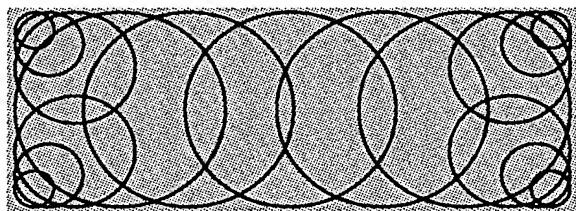

(c) LOCUS OF nB CENTERS = SKELETON

FIG. 7